Acute vomiting in a 1 month old baby boy – the colour of the vomitus matters !

Medical Update Group – UOM 11 Sept 2019 Radio-clinical case in pediatric surgery

Dr Kevin Teerovengadum - Consultant Pediatric surgeon, Wellkin Hospital

Referral

- Recent case
- Phone call from an experienced pediatrician for referral of a 26 days old baby boy with acute vomiting
- Vomiting curd milk / severe dehydration / BW 3.1kg and actual weight 2.9kg (failure to thrive) / on examination – distended upper part of stomach with visible peristaltic movements of stomach
- Probable diagnosis : hypertrophic pyloric stenosis

Admission

- Severe dehydration -> IV fluids started bolus 10ml/kg NS over 30min
- Blood investigations sent and urgent abdominal ultrasound requested
- US done within 1h of admission : report relayed to me by phone by RMO in pediatric ward – very large distended stomach , rest of intestines look flat, compatible with HPS
- OT booked for surgery the next morning

Examination and history taking

- Baby very weak / unusual for HPS particulary after bolus N/S
- Upper part of abdomen distended/ no olive palpated
- Episode of acute vomiting at Day 9 of life admitted for less than 24h in public hospital – no report / ? AGE
- Blood results : Cl 101 mmol/L (98-108), Hb 9 g/dL
- Gut feeling of something unusual when I saw a green colour patch on the baby's bib...

"Se méfier de la solution de facilité..."

- Already 8pm
- OT was booked for next morning
- But ...
- " tout vomissement bilieux chez un nouveau-ne doit etre considere comme un volulus intestinal jusqu'a preuve du contraire..."
- Urgent contrast study upper GI series.

What we normally see

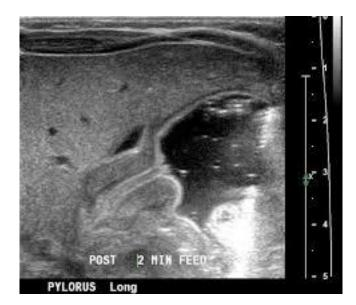

Upper GI contrast study

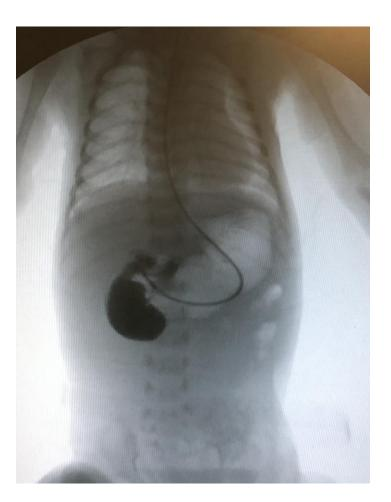

What we expect to see

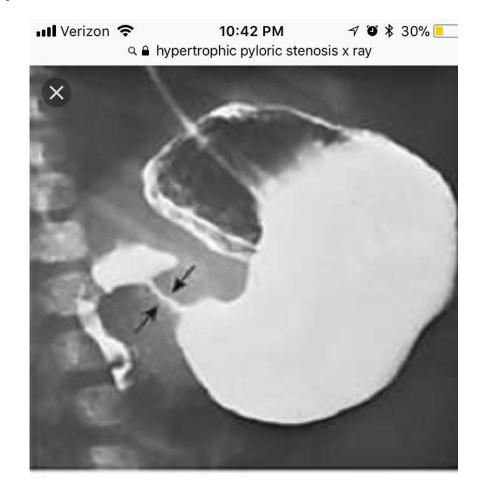

Surgery

- Called anesthetist for immediate surgery (11pm)
- Risk of intestinal gangrene surgery cannot wait for next morning
- Diagnosis of malrotation of gut confirmed

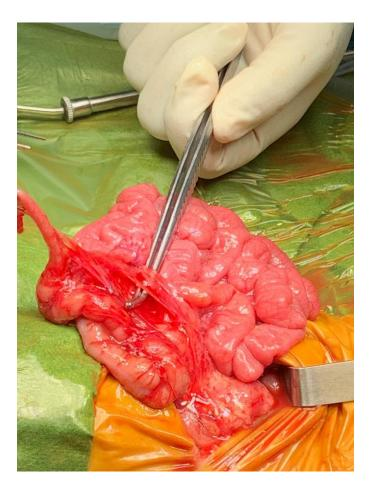

Α

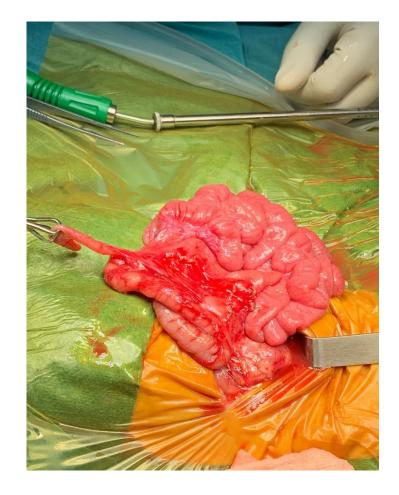

After reduction of midgut volvulus, an abnormal band (Ladd's band) is seen crossing the root of the mesentery

After section of Ladd's band

Outcome

- Good
- Baby could be extubated immediately after surgery and could be fed after 24h
- Stayed 5 days for full recovery
- 10 days postop: weight=3.3kg

Conclusion and take home msgs

- In pediatrics, always pay attention to details (normal Cl ob blood, abnormally weak baby, episode of vomiting at Day 9 of life...)
- See radiological images yourself instead of just reading reports
- For a surgeon, always be ever ready to challenge the "referral diagnosis" / always start with a clean sheet / **tjs se méfier...**